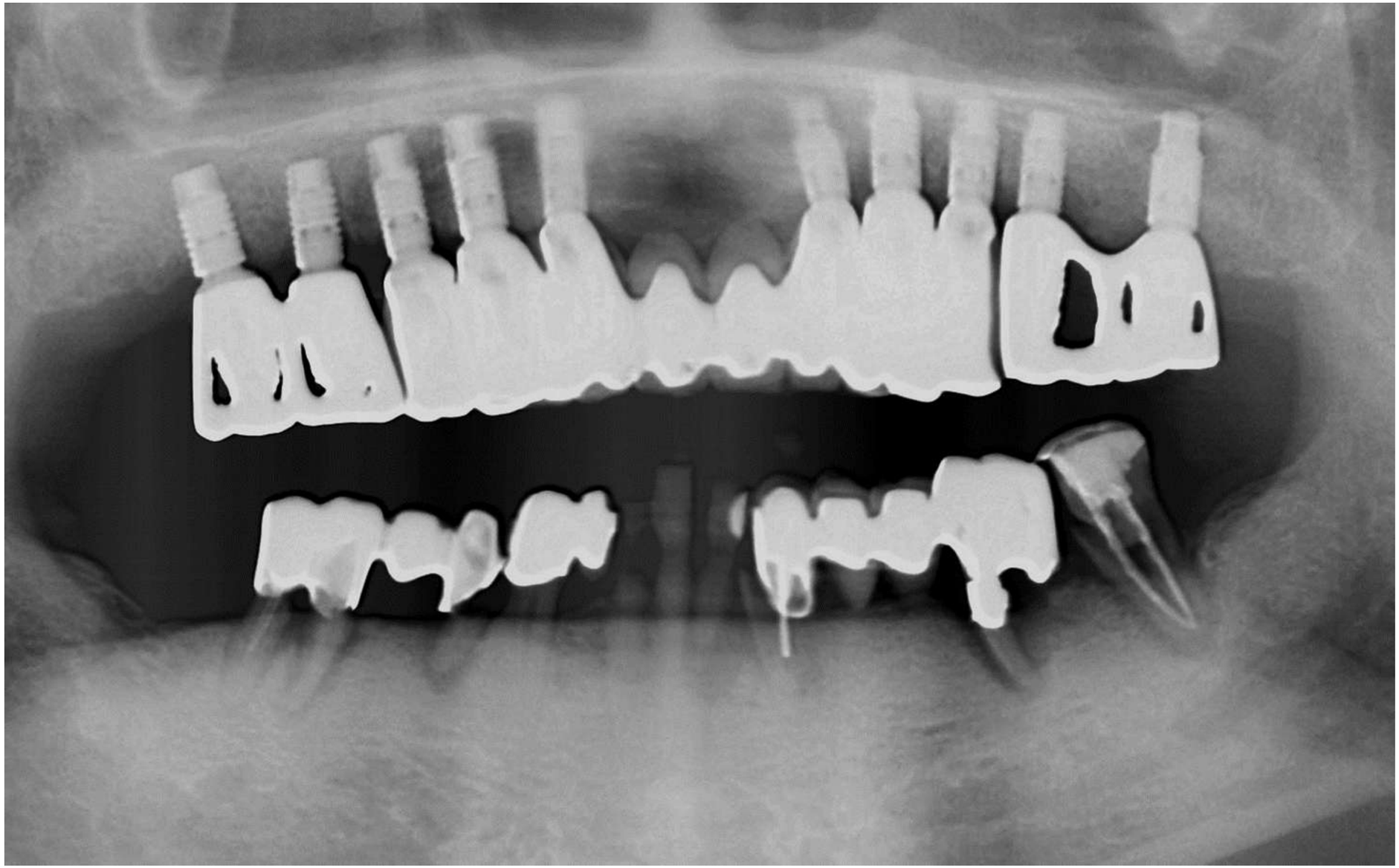

Patient presented with mobile teeth and Mandibular pain

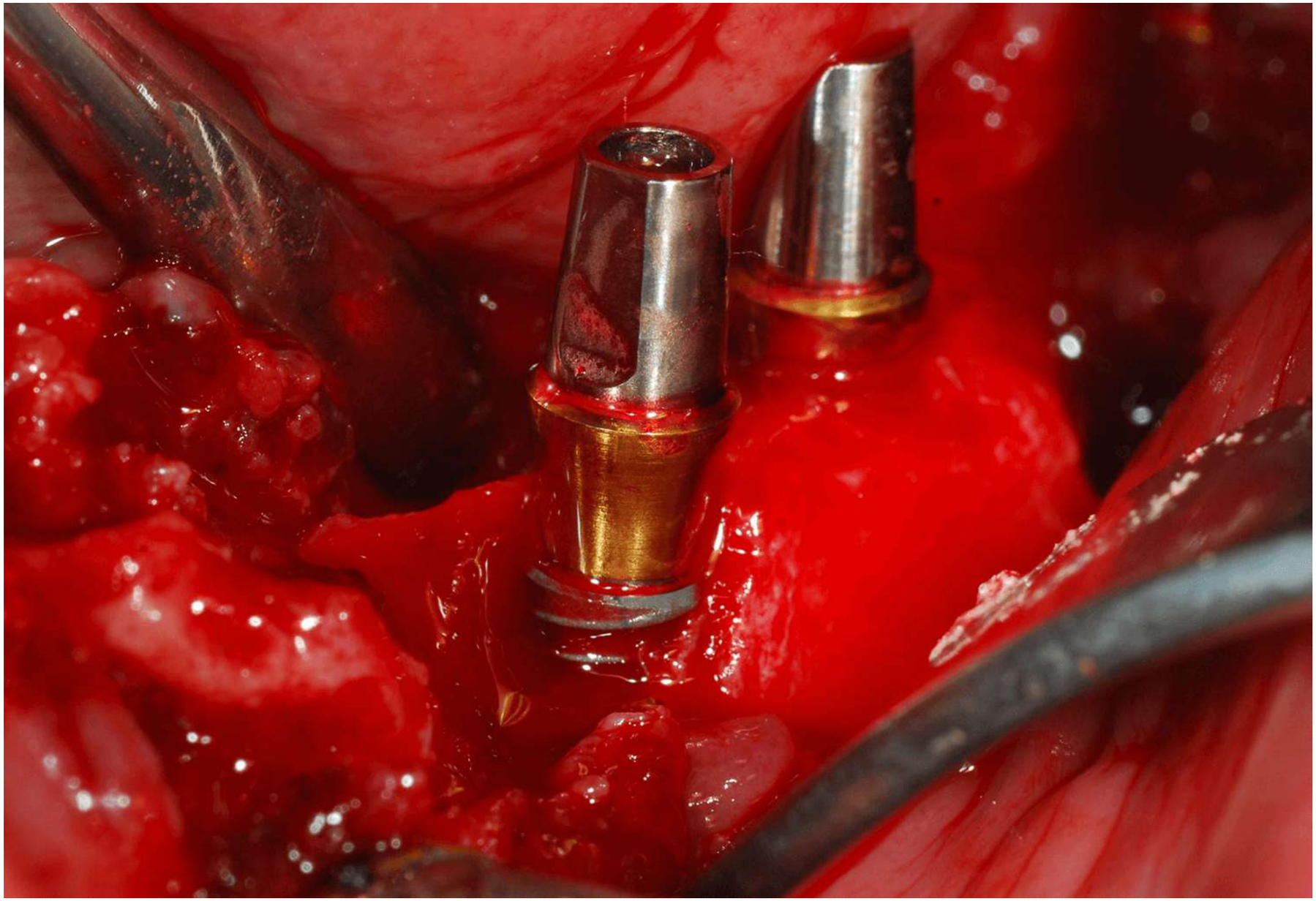

Implants were immediately placed and loaded

BoneSigma™ BCP was placed near the implant site and InterOss® the pontic site

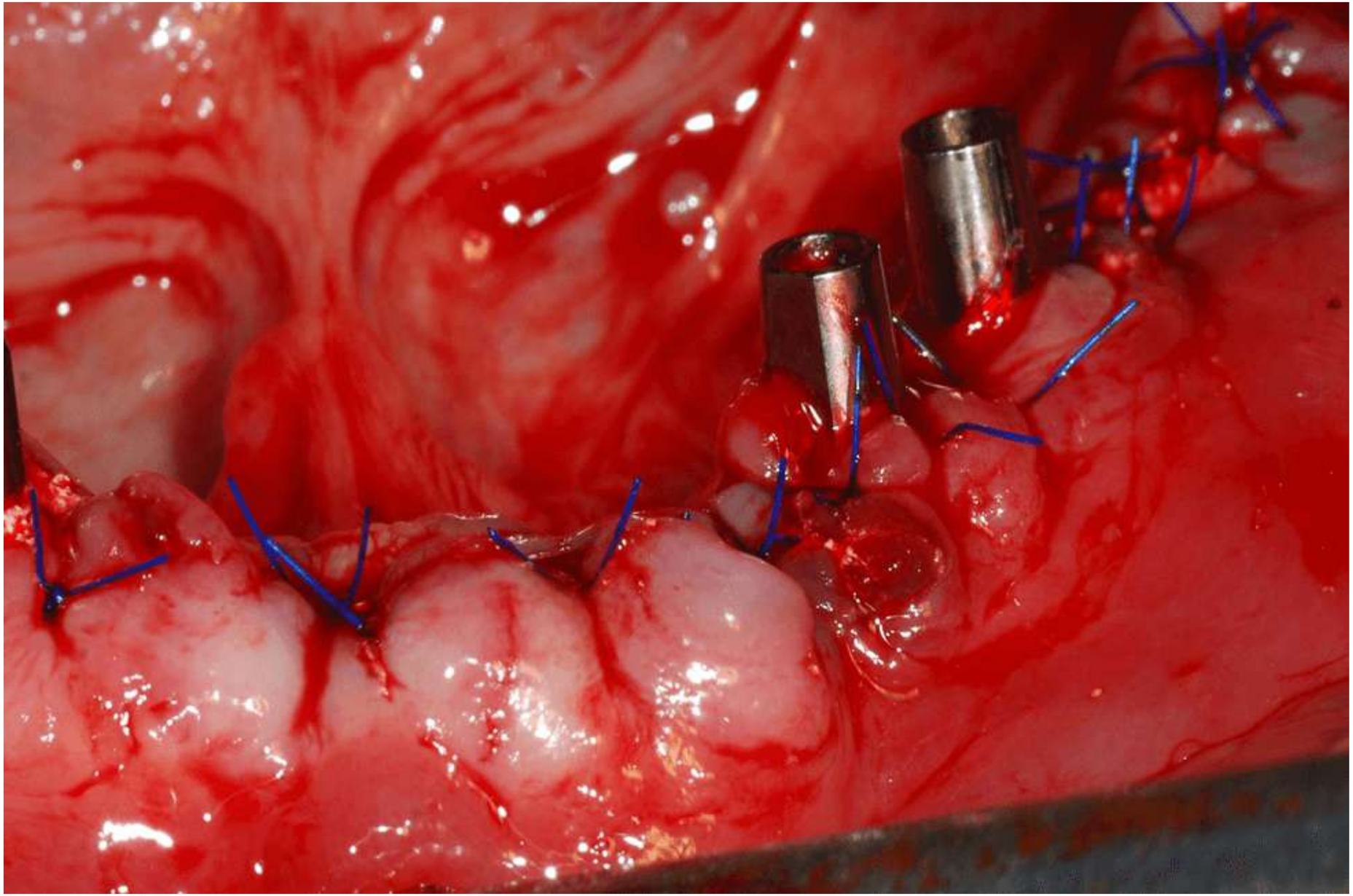

Site Closure Abutment level impressions were taken

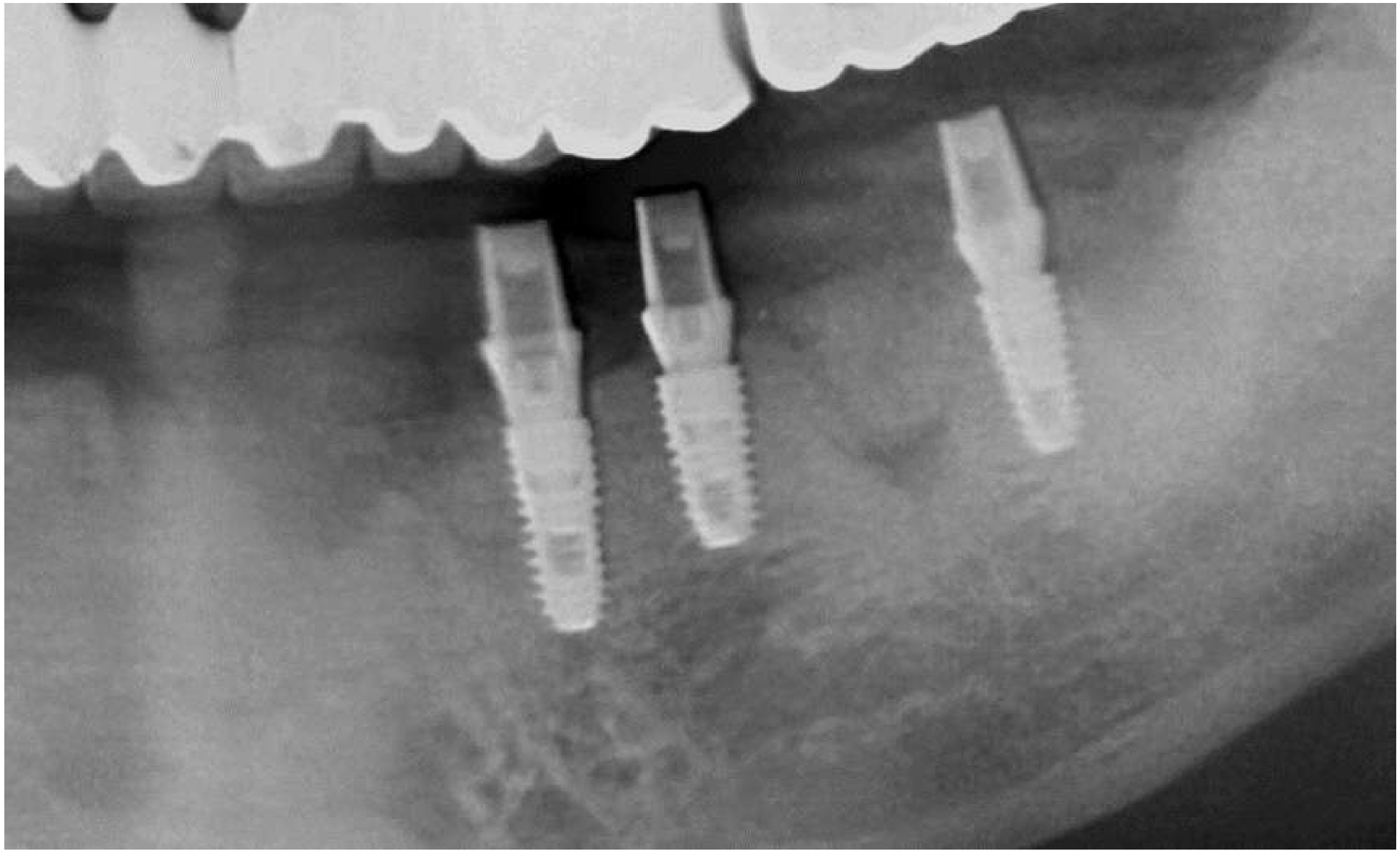

Postoperative x-ray

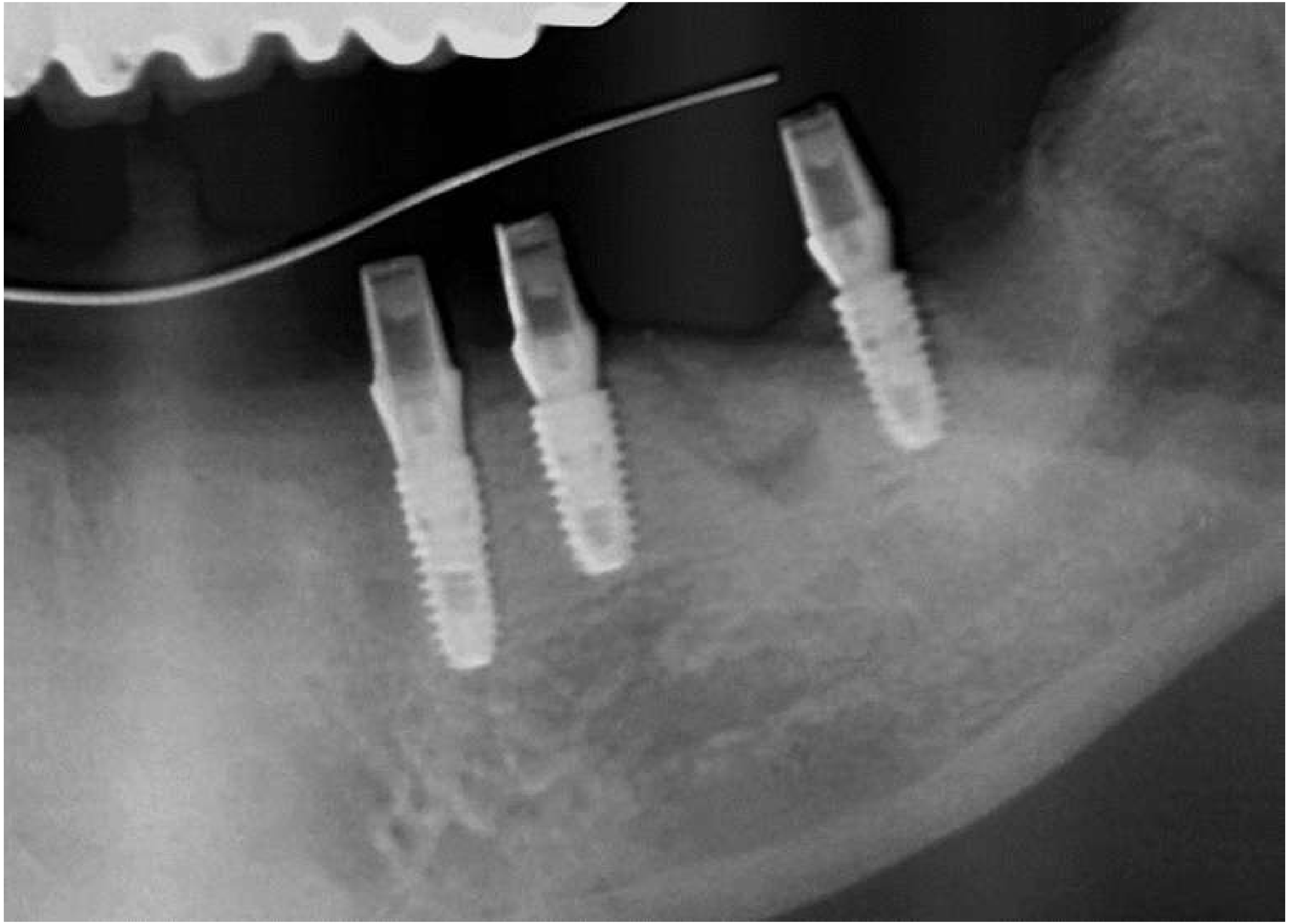

One month healing time (line indicates the impression level at the time of implant placement)

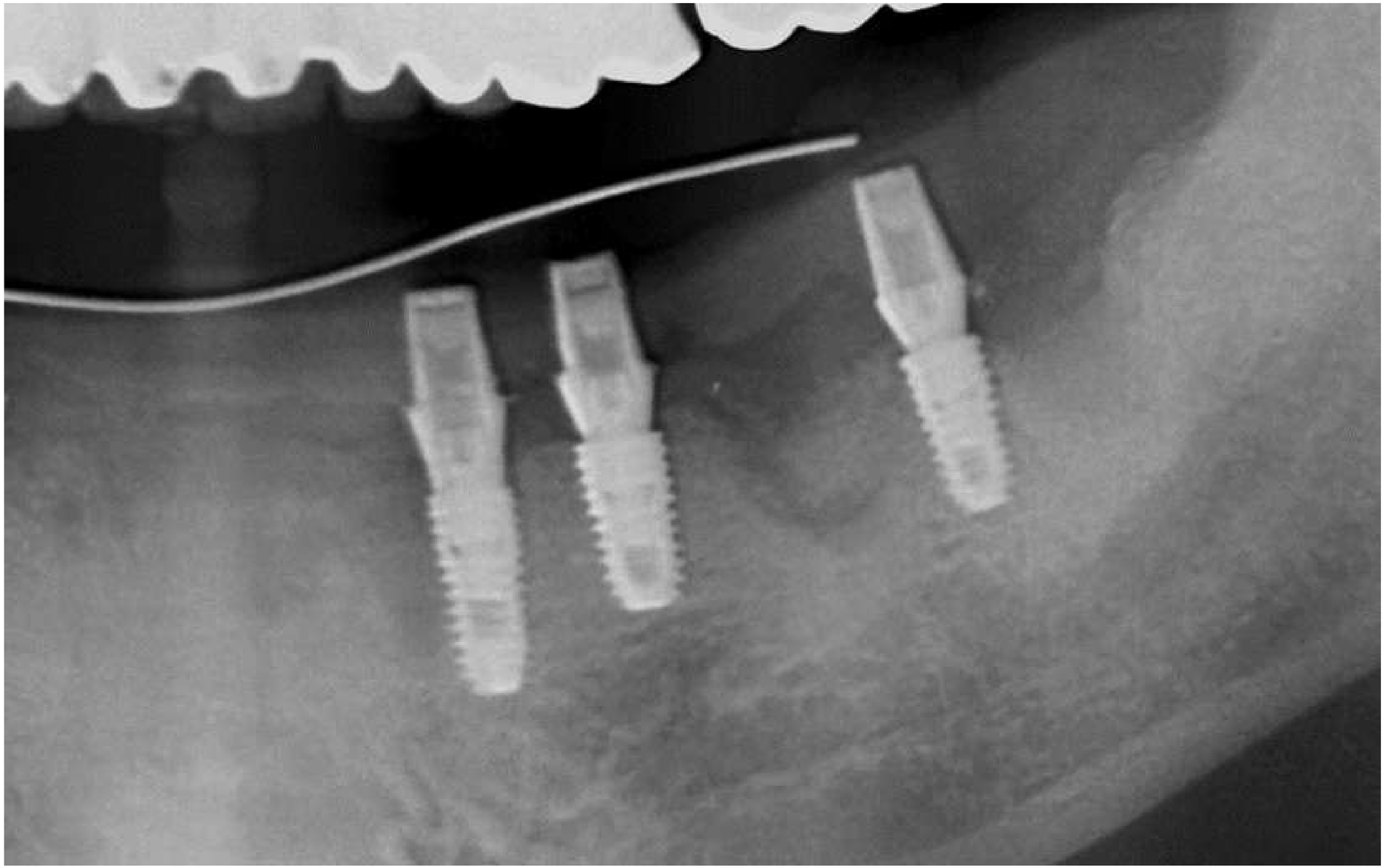

Two month healing time (line indicates the impression level at the time of implant placement)

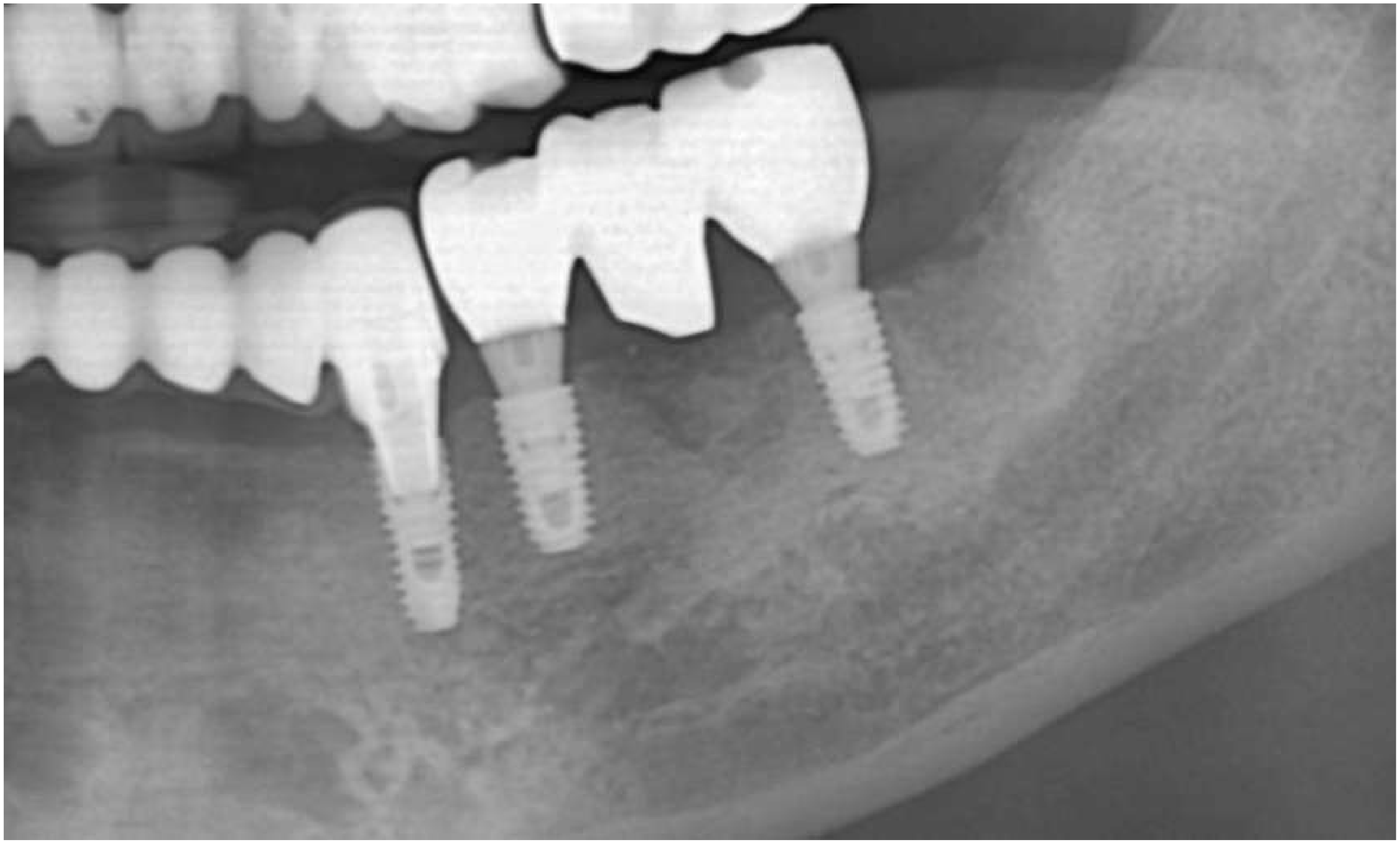

Six month healing time

Final restoration